



Decisions to Treat

Class I

- Primary and Permanent Teeth
- Amalgam
- Composite
- Incomplete Caries Removal

Class II

- Amalgam
- Composite
- Critical Issues

Restorative Materials for Intracoronal Restorations

Decisions for Treatment

Past – Clinical/radiographic identification of a lesion.

Present -- Decisions are complex involving understanding the natural history of the carious process, better diagnosis of disease, risk assessment, evidence of outcomes, ability of an individual to change their risk and informed consent.

False Negative – explorer does not stick, but caries in dentin



False Positive - explorer sticks in fissure



With the Visual-Tactile (Mirror-Explorer) Criteria in Fissure Caries

Sensitivity = Ability of a diagnostic test to correctly identify those teeth that have caries (39% sensitivity means that 61% of the time the lesion was not detected) – false negative

Specificity = Ability of a diagnostic test to correctly identify those teeth that do not have caries (94% specificity means that 6% of the time a lesion was identified that was not really there) – false positive

Different Criteria for Fissure Caries

Knowing that sealants arrest undetected and small enamel caries, can we move to criteria? --

- Is there a hole in the tooth?
- Is there shadowing under the enamel?
- Is there radioluciency evident on bitewings?





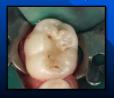

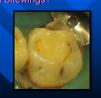

Treatment Planning Fissure Caries

	LOW RISK	MODERATE RISK	HIGH RISK
<u>Restorative</u> <u>Therapy</u>	None	Sealants Restoration of cavitated lesions Restoration of fissures with shadowing	Sealants (with caution) Restoration of cavitated lesions Restoration of fissures with shadowing.

Outline

Decisions to Treat

Class I

- Primary and Permanent Teeth
- Amalgam
- Composite
- Incomplete Caries Removal
- Class II
 - Amalgam
 - Composite
 - Critical Issues

Principles of Preparations in Primary Teeth

- Smaller preparations due to smaller teeth.
- Shallower preparation (just into dentin)
- Internal angles rounded to reduce internal stress

Outline

Decisions to Treat

Class

- Primary and Permanent Teeth
- Amalgam
- Composite
- Incomplete Caries Removal

Class II

- Amalgam
- Composite
- Critical Issues

Restorative Materials for Intracoronal Restorations

Advantages of Amalgam Restorations

- Less technique sensitive; better predictability of success
- Able to be placed without absolute moisture control
- Better wear resistance, especially in areas of occlusion
- Cheaper than composite materials
- Quicker than composites
- Some clinical trials in children show greater life span

Amalgam preparations - Include fissures in preparation















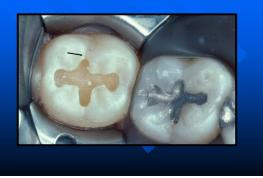

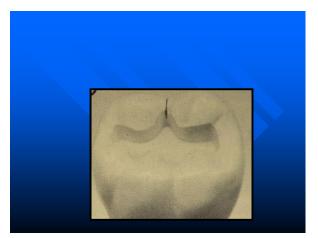

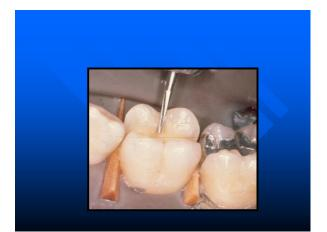

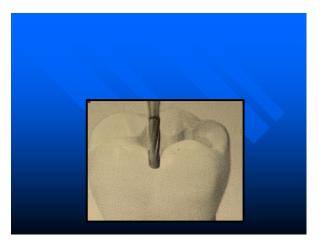

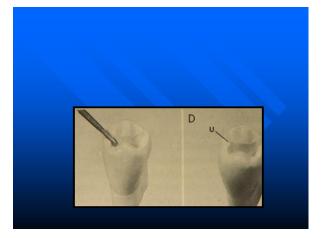

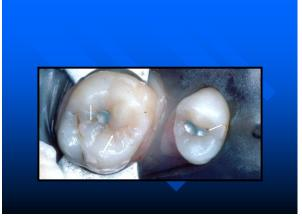

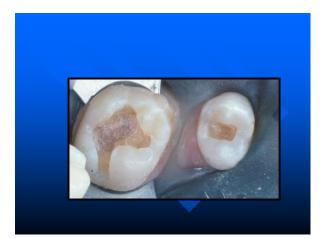

Conservative preparation that includes all fissures





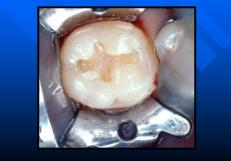

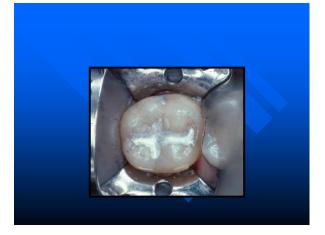

Outline

Decisions to Treat

- lass I
- Primary and Permanent Teeth
- Amalgam
- Composite
- Incomplete Caries Removal

Class II

- Amalgam
- Composite
- Critical Issues

Restorative Materials for Intracoronal Restorations

Advantages of Composite Restorations

- Leakage less, especially with dentin bonding
- Better aesthetics
- No concern about mercury
- Lower thermal conductivity
- Bonds tooth together
- Do not have to remove as much tooth structure

Treating the Routine Fissure Carious Lesion









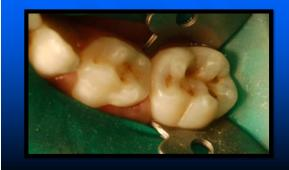

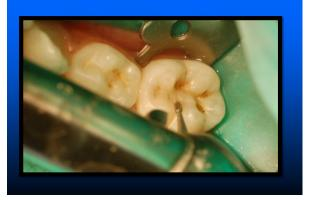

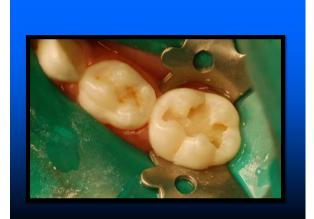

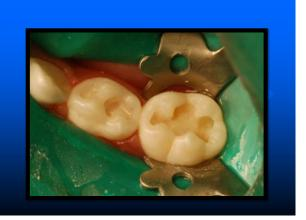

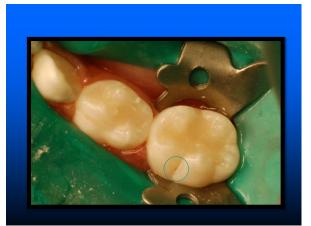

8/15/2016



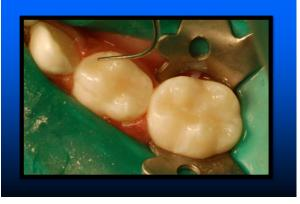

Treating Fissures with Shadows







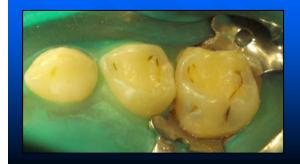

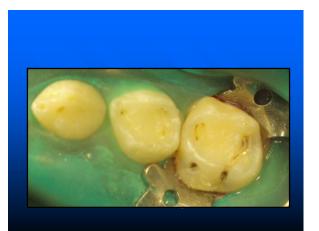

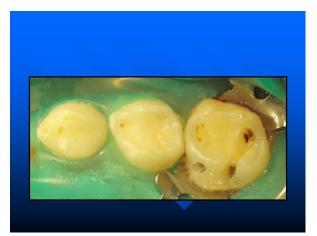

Caries Spread in the Dentin



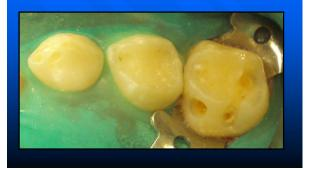

Caries Removed



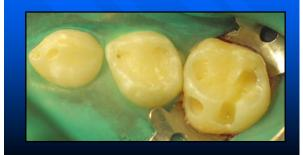

Initial Layer of Flowable Composite



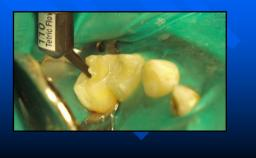

Partially Filled with Flowable Composite



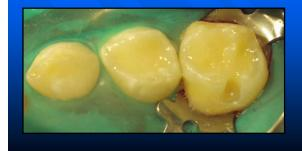

Completed with Filled Resin



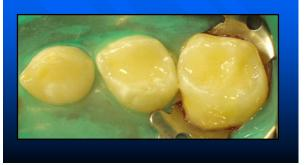

Sealant over Composite Restoration



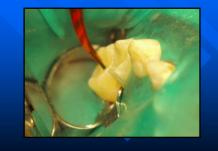

Completed Class I Restorations



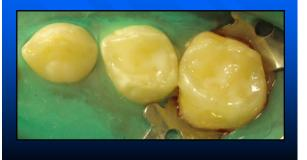

Outline

Decisions to Treat

- Composite

- Class II
 - Amalgam - Composite
 - Critical Issues

Restorative Materials for Intracoronal Restorations

Treating Deep Caries – Incomplete Caries Removal



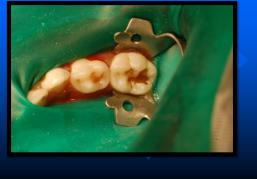

CLINICAL REVIEW	
F. Schwendicke*, C.E. Dörfer, and S. Paris	Incomplete Caries Removal:
Department for Conservative Dentisity and Petriodontology, Christian-Albechts-University, Attrodd-Heller-Str. 3, 24105 Kiel, Germany: *ceresponding author, achivershickeigi kompacturisitoit-de	A Systematic Review and Meta-analysis
J Dent Res 92(4):306-314, 2013	

Less Pulp Exposures





Outline Carious Lesion with a Football Diamond



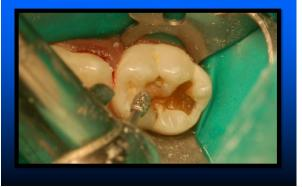

Caries Outlined



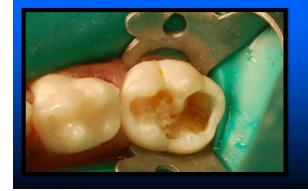

Remove Soft Caries



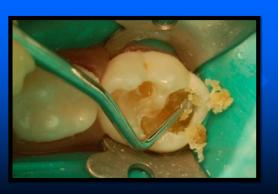

Woody Dentin Over Pulp Not Removed



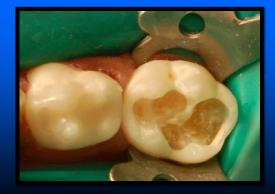

Base of Glass Ionomer



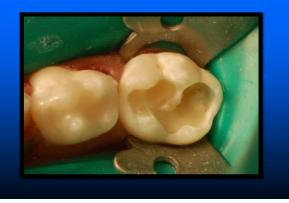

Restoration



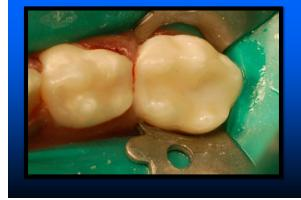

Outline

Decisions to Trea

Class I

- Primary and Permanent Teeth
- Amalgam
- Composite
- Incomplete Caries Removal

Class II

- Amalgam
- Composite
- Critical Issues

Restorative Materials for Intracoronal Restorations

With the Radiographic Criteria of Enamel Proximal Lesions

Sensitivity = Ability of a diagnostic test to correctly identify those teeth that have caries (30% sensitivity means that 70% of the time the lesion was not detected) – false negative

Specificity = Ability of a diagnostic test to correctly identify those teeth that do not have caries (76% specificity means that 24% of the time a lesion was identified that was not really there) – false positive

Treatment Planning Proximal Caries

	LOW RISK	MODERATE RISK	HIGH RISK
<u>Restorative</u> <u>Therapy</u>	None	Monitor enamel proximal lesions Restoration of progressing lesions	Restoration of enamel proximal lesions Restoration of progressing lesions Restoration of cavitated lesions Aggressive treatment to minimize continued caries progression

Isthmus= 1/3 to 1/2 intercuspal distance



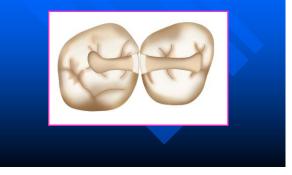

Outline

Decisions to Treat

- Amalgam
- CompositeIncomplete Caries Removal

Class II

- Amalgam
- Composite
- Critical Issues

Restorative Materials for Intracoronal Restorations

Proximal lesions on distal of first and mesial of second molars





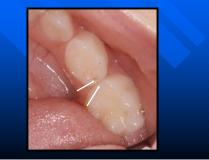

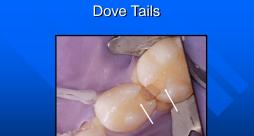

Bonding Agent



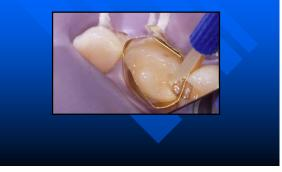

Small Drop of Flowable Composite in Proximal Box



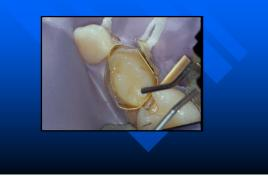

Filled with Condensable Composite



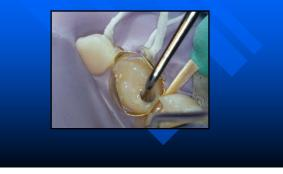

Complete and Finish One Restoration





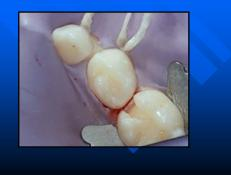

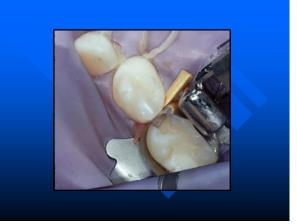

Outline

Decisions to Treat

- Amalgam
- CompositeIncomplete Caries Removal

- Amalgam
- Composite
- Critical Issues

Restorative Materials for Intracoronal Restorations

Which lesions need to be restored?; Which will progress?



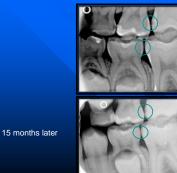

latrogenic Adjacent Tooth Damage

- 97% of adjacent teeth had a preparation trauma
- statistically significant increase of damage was found on distal surfaces
- Over time operative treatment was performed on 10% of the undamaged test surfaces and on 35% of the damaged ones



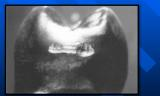

Journal of Dentistry 2003; 31: 291-296; J Dent Res 1992; 71: 1370-1373

Outline

Decisions to Treat

Class I

- Primary and Permanent Teeth
- Amalgam
- Composite
- Incomplete Caries Removal

Class II

- Amalgam
- Composite
- Critical Issues

Restorative Materials for Intracoronal Restorations

	Class I	Class II	Class III	Class IV	Class V	
Amalgam	Strong Evidence	Strong Evidence	No Data	No Data	No Data	
Composite	Strong Evidence	Expert opinion for	Expert opinion for	No Data	Expert opinion for	
Glass Ionomer	Strong Evidence **	Against	Evidence in Favor	No Data	Evidence in Favor	
RMGIC	Strong Evidence	Evidence in favor	Expert opinion for	No Data	Expert opinion for	
Compomers	Evidence in favor	Evidence in favor	No Data	No Data	Expert opinion for	
SSC	Strong Evidence ***	Strong evidence ***	Expert opinion for	Expert opinion for	Expert opinion for	

Expert opinion Expert opinion for for for

N/A

Anterior Crowns N/A

Restorative Materials -- Primary Teeth

Restora	itive Ma	terials -	- Permanent Teeth			
	Class I	Class II	Class III	Class IV	Class	

	Class I	Class II	Class III	Class IV	Class V
Amalgam	Strong Evidence	Strong Evidence	No Data	No Data	No Data
Composite	Strong Evidence	Evidence in Favor	Expert opinion for	Expert opinion for	Evidence in Favor
Glass lonomer	Strong evidence*	Against	Expert opinion for	No Data	Expert opinion for
RMGIC	Expert opinion for	Expert opinion against	Expert opinion for	No data	Evidence in favor
Compomers	Evidence in favor	No Data	Expert opinion for	No Data	Expert opinion for
SSC **	No Data	No Data	No Data	No Data	No Data
Anterior Crowns ***	N/A	N/A	No Data	No data	No data











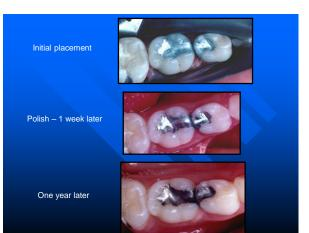

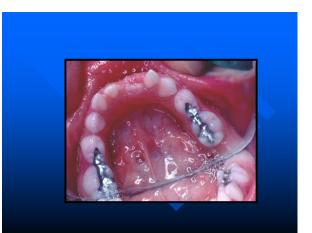

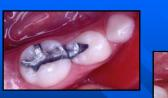

1 year recall





